

成人股骨頭 骨枯的西醫診治

髖關節 (大髀鉸)骨枯

葉紹亮醫生 - 骨科專科醫生



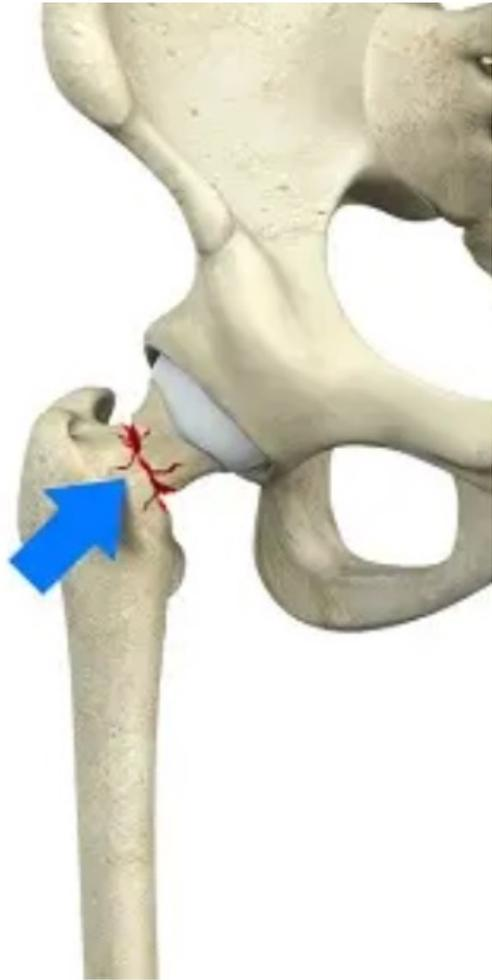

創傷性



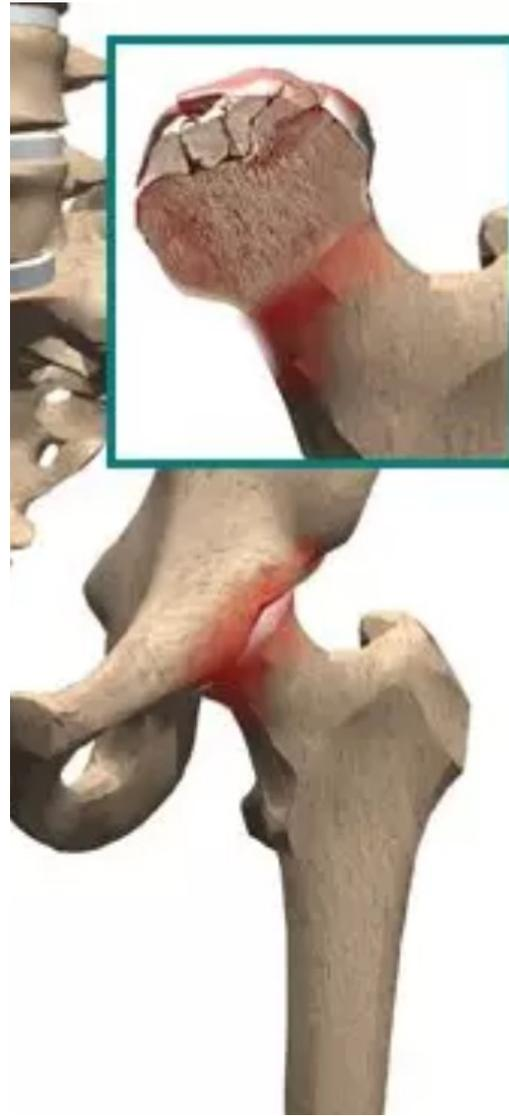

非創傷性

- 高劑量類固醇
- 酗酒
- 類風濕病
- 特發性



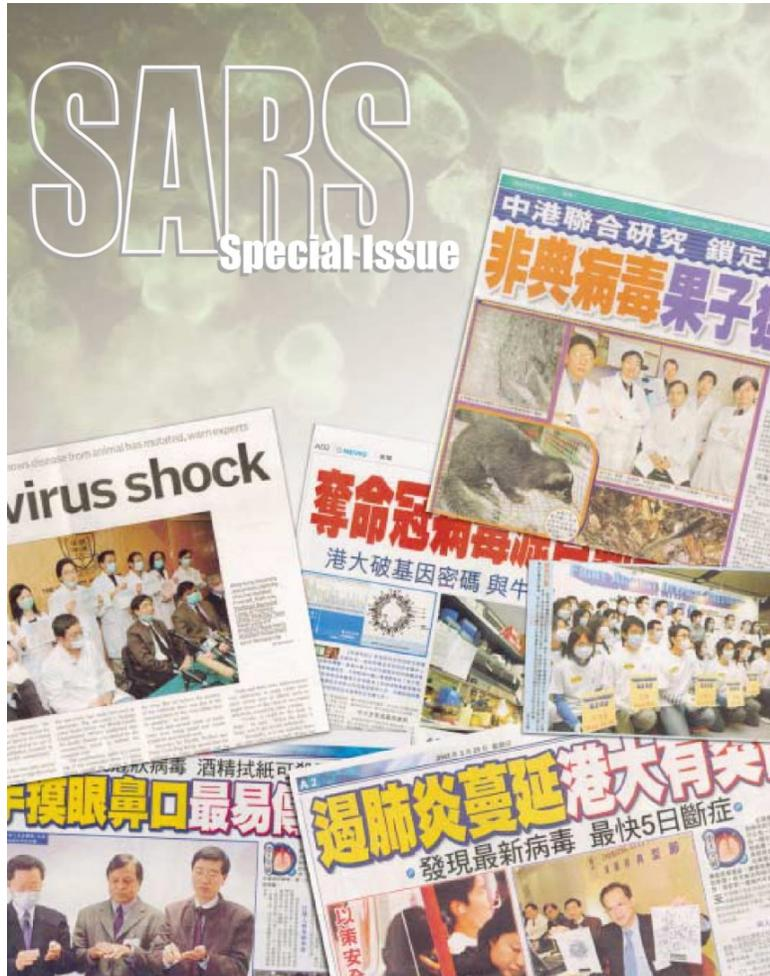

2003 SARS

~10% 康復者 患髖關節骨枯



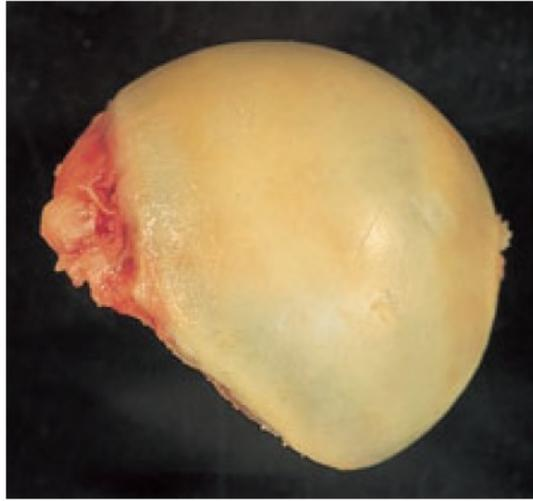

(a)



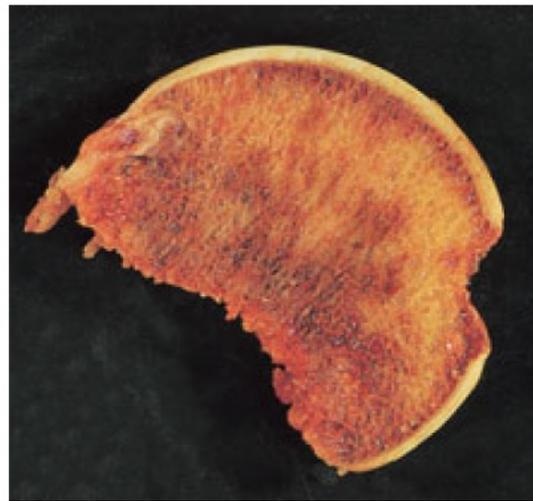

(b)



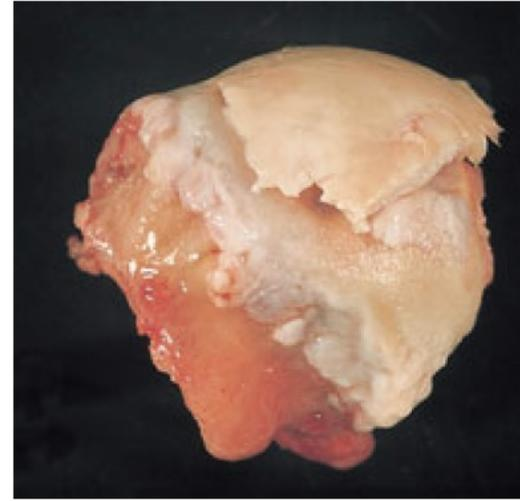

(c)



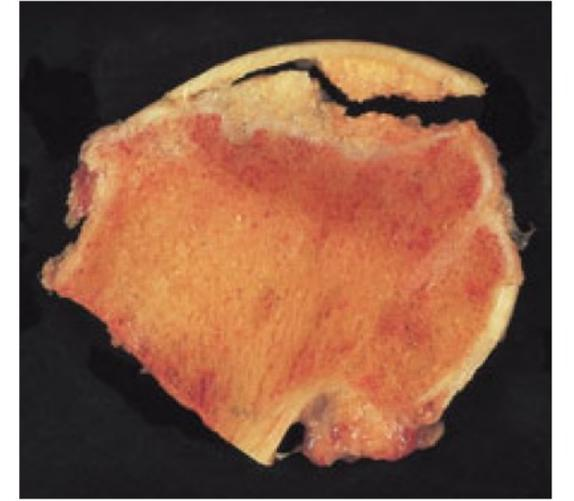

(d)



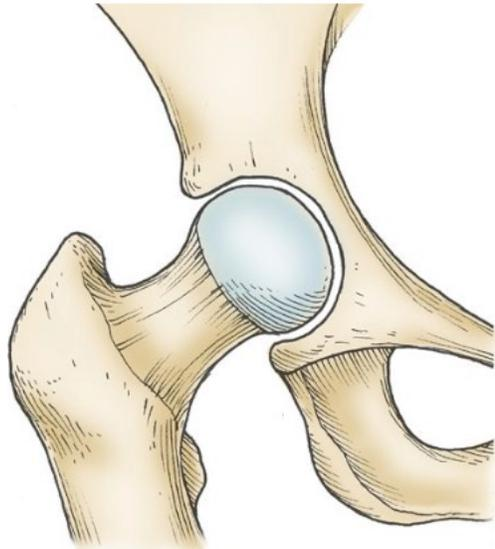

Stage I



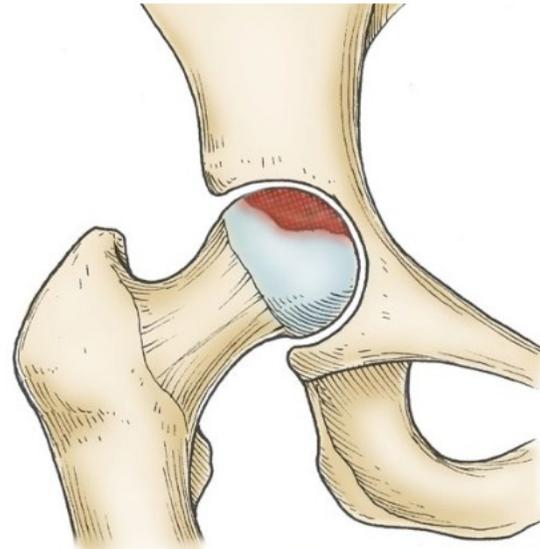

Stage II



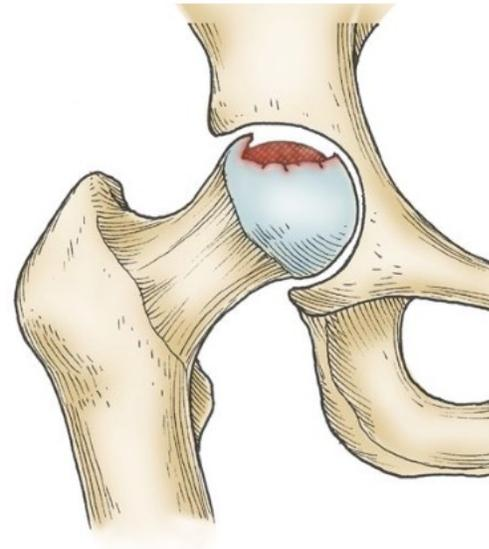

Stage III



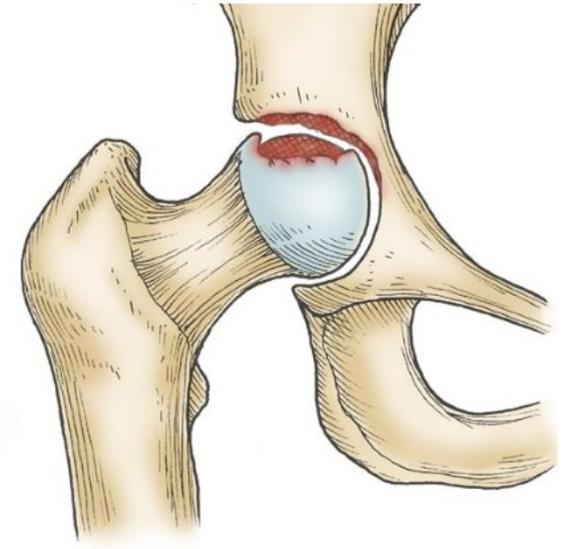

Stage IV



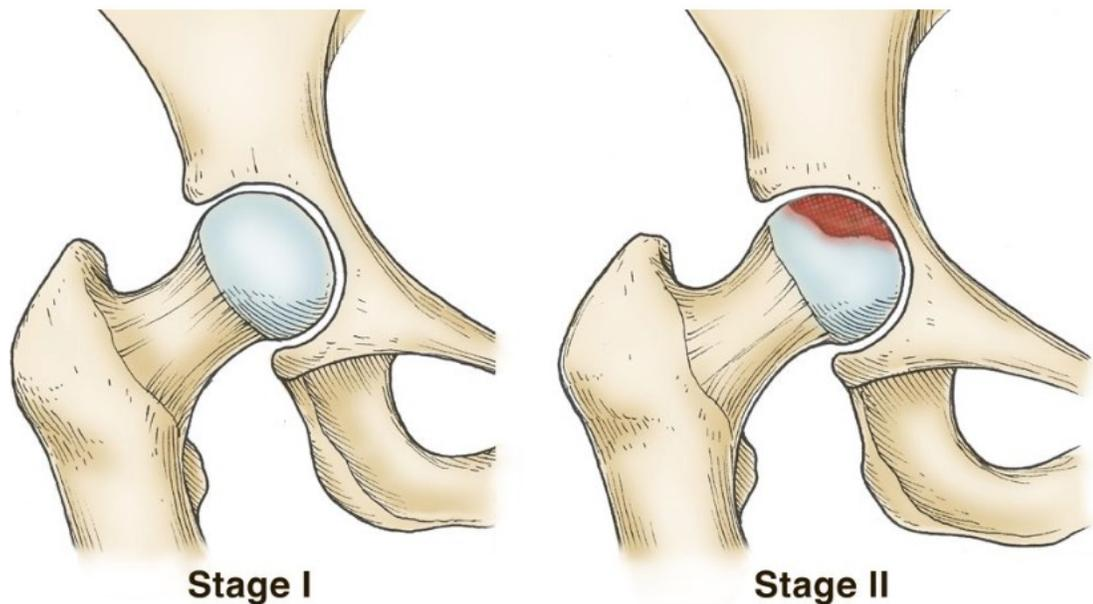

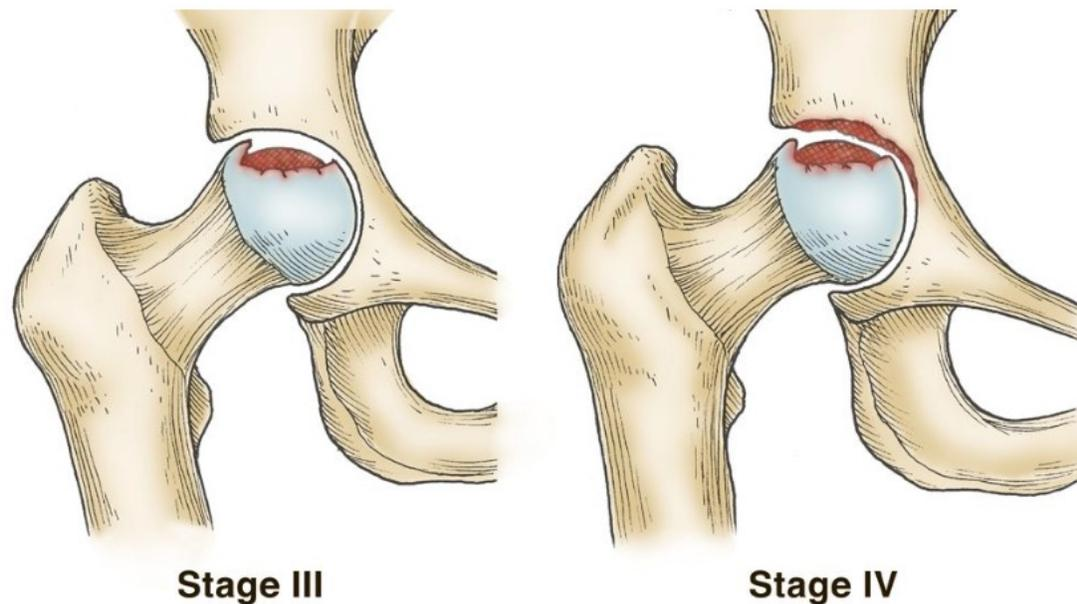

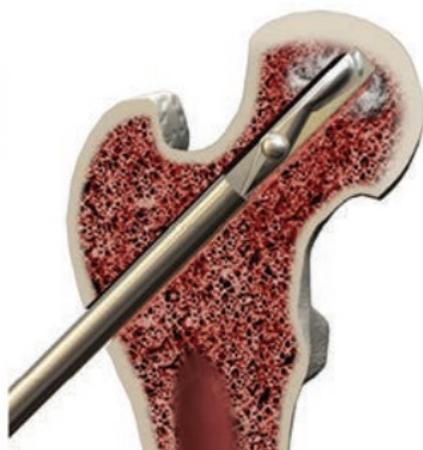

核心減壓手術



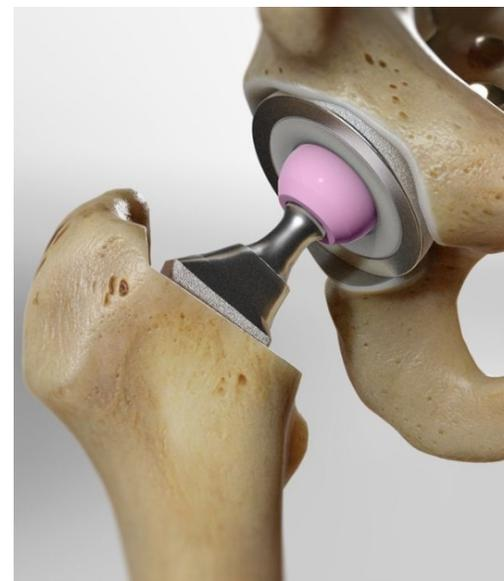

全髌關節置換術



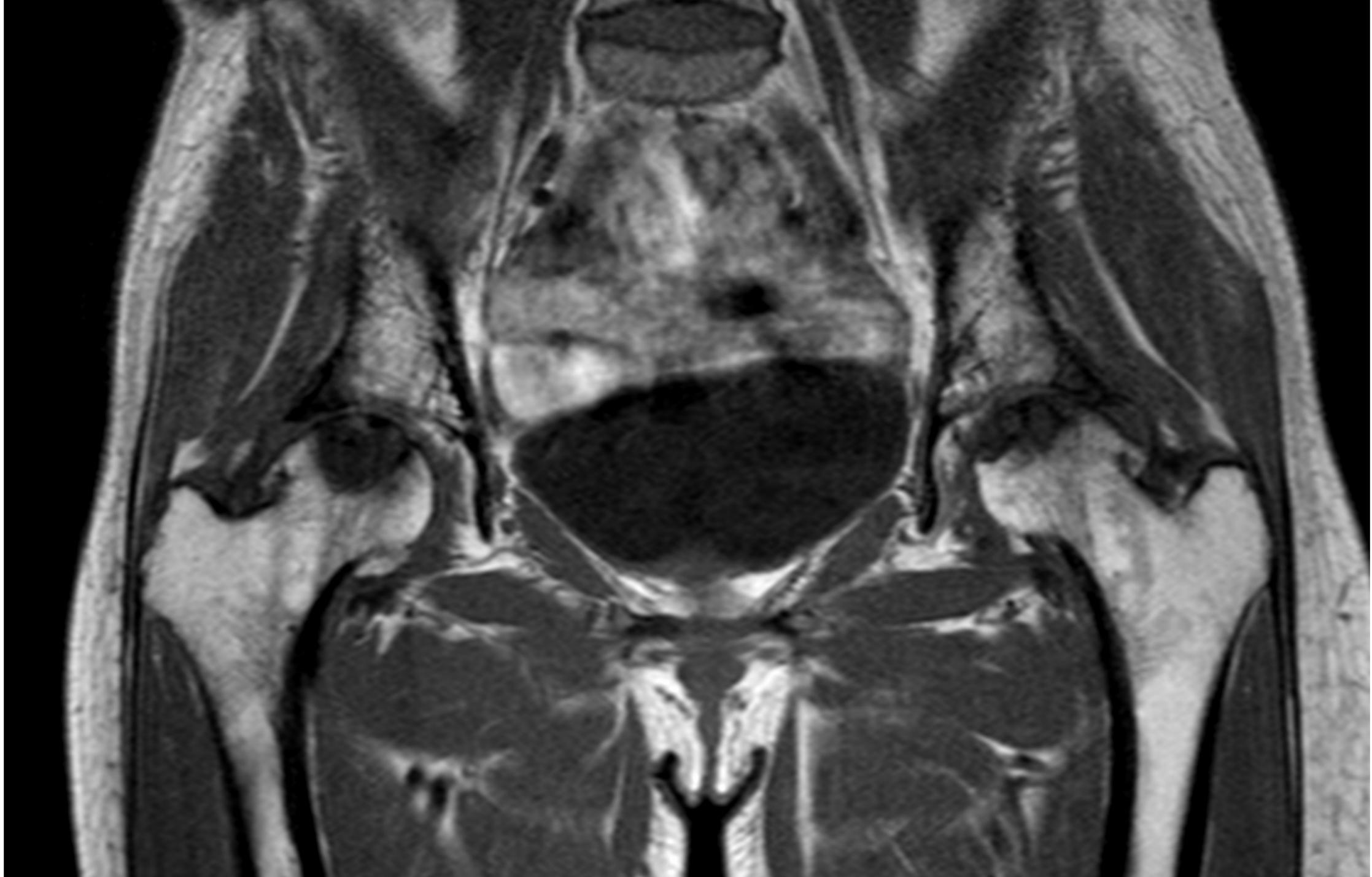

2024

1961



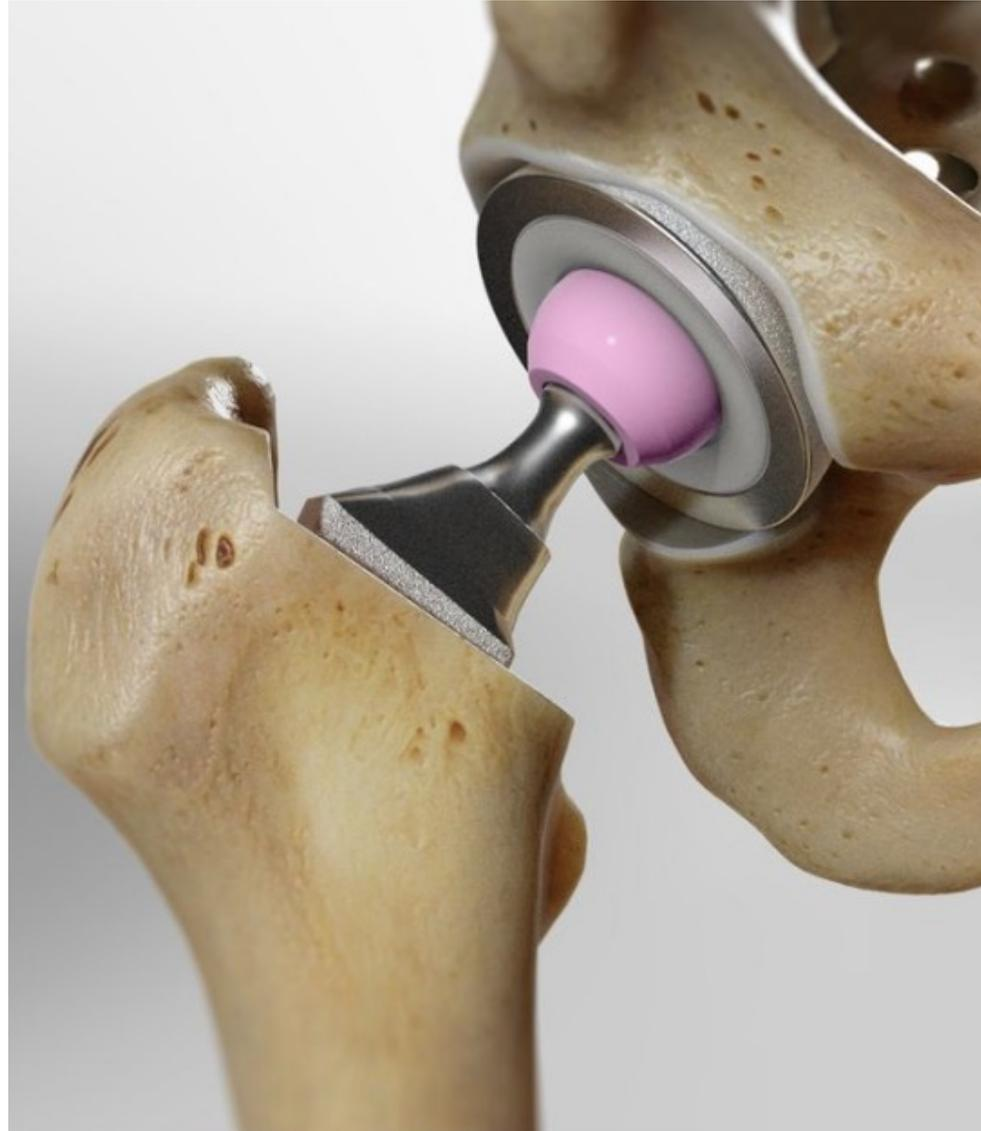

人工機械臂

